

Broomfield VascLab		
Hosp Number	Consultant IP	Date exam 30-04-2019

# LOWER LIMB COLOUR DUPLEX VENOUS ASSESSMENT

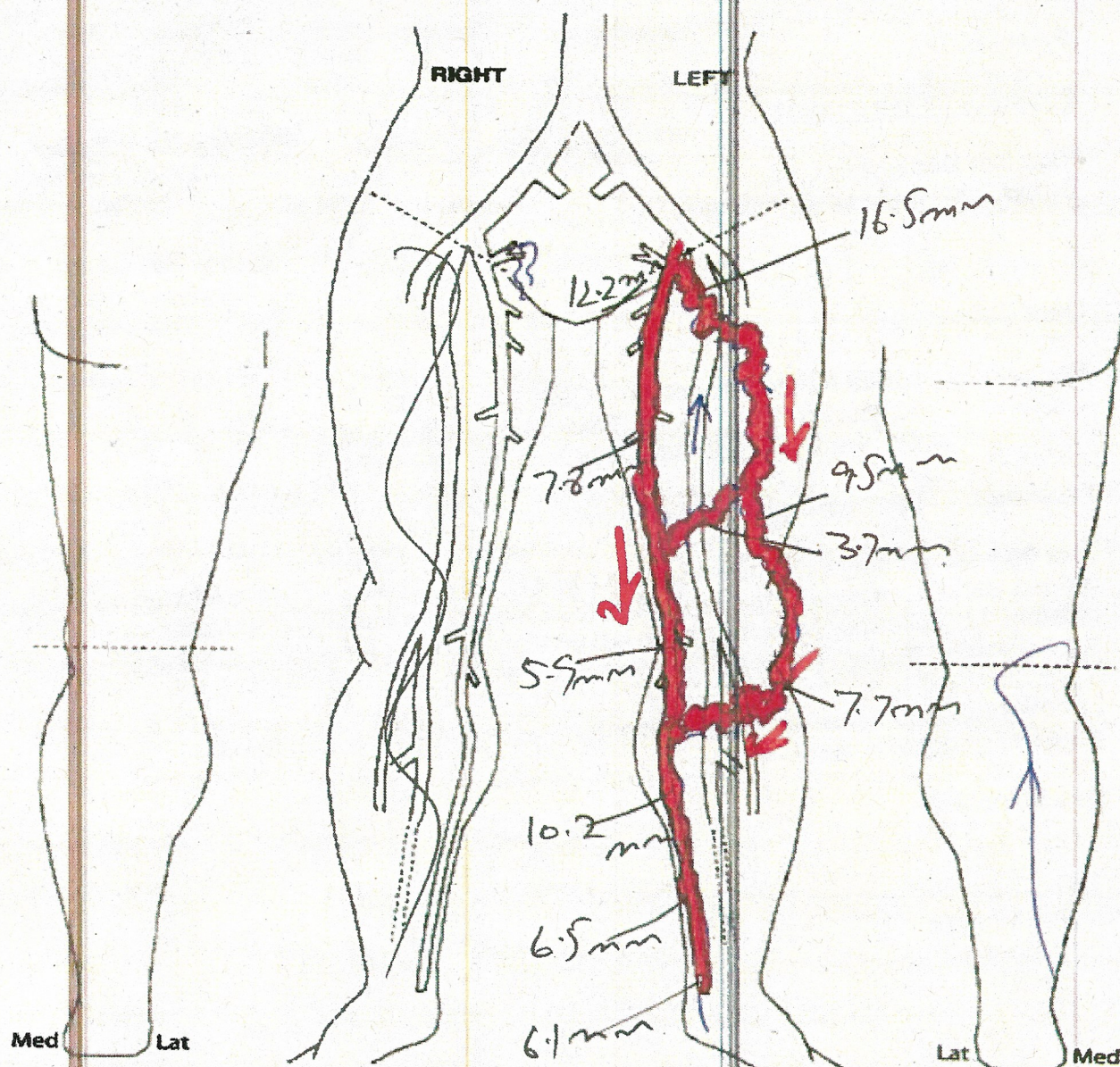

Left Leg;

LSV is incompetent from SFJ to its entirety, diameter ranges from 5.9mm to 12.2mm .

Anterior thigh vein is incompetent and tortuous communicates with LSV above knee and continue downward swings around patella and joins with LSV below knee. (dia 7.7mm to 16.5mm)

SSV and deep veins are patent and competent.

Scan performed and reported by:

*[Signature]*